Topography



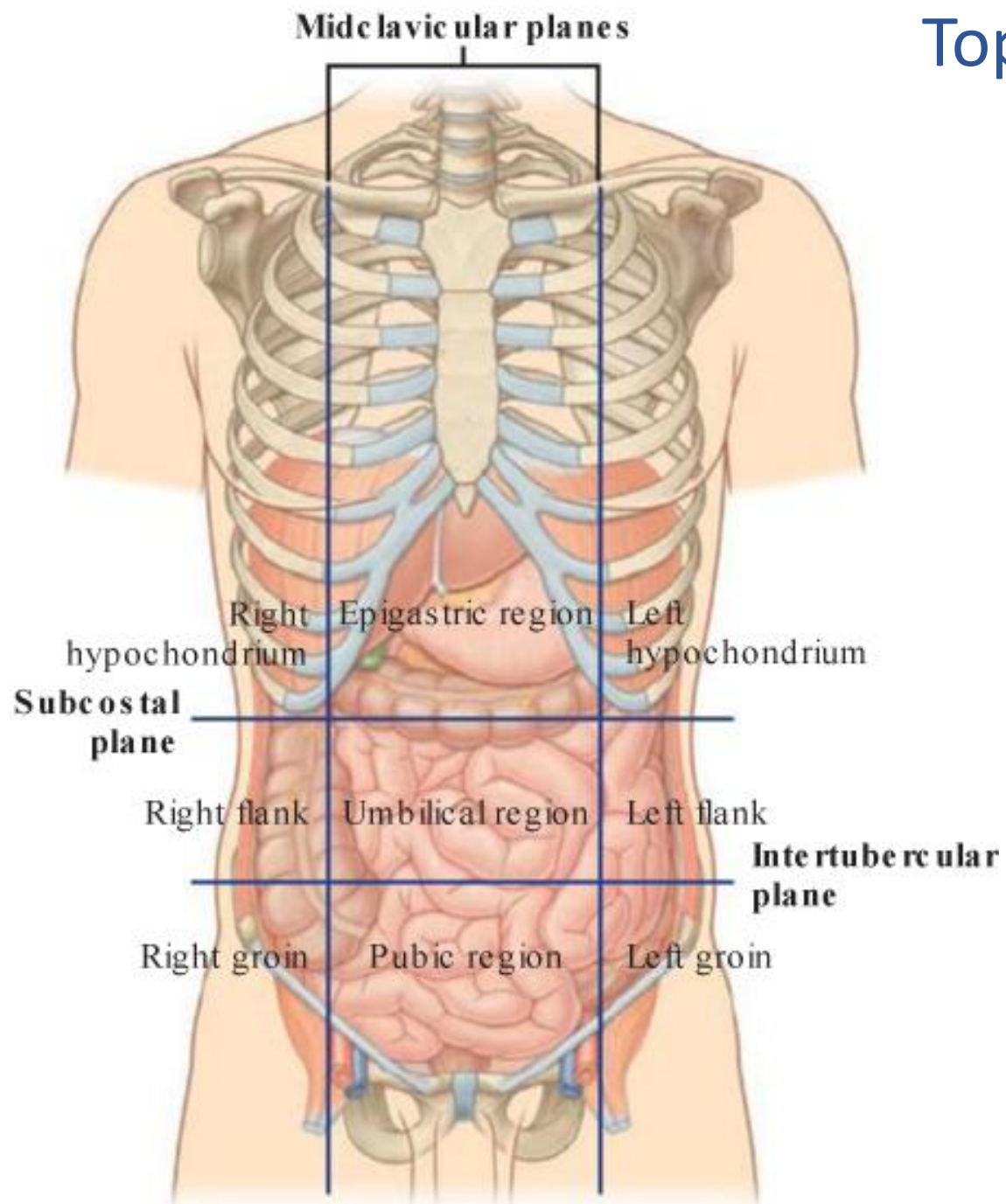

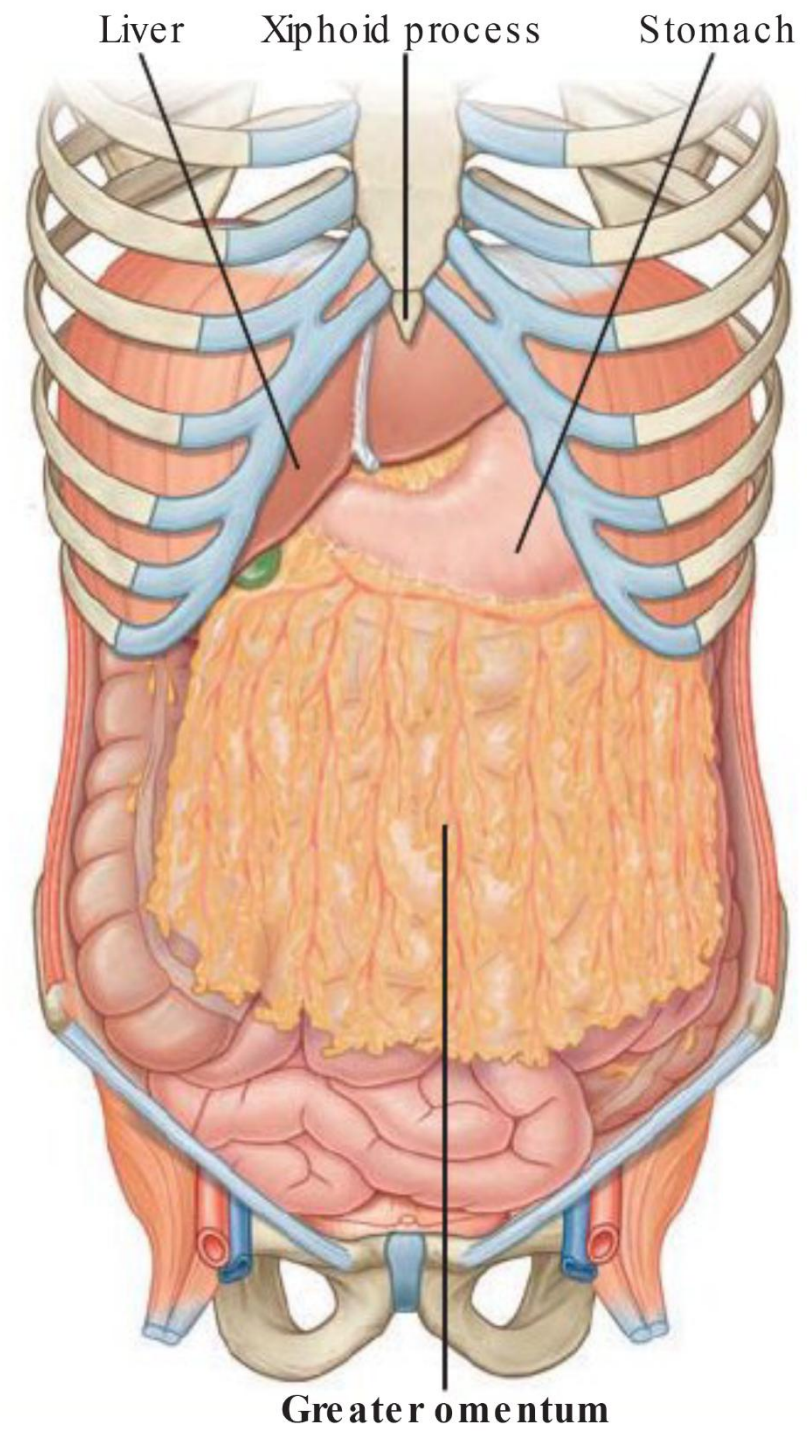

Peritoneal relations of the liver



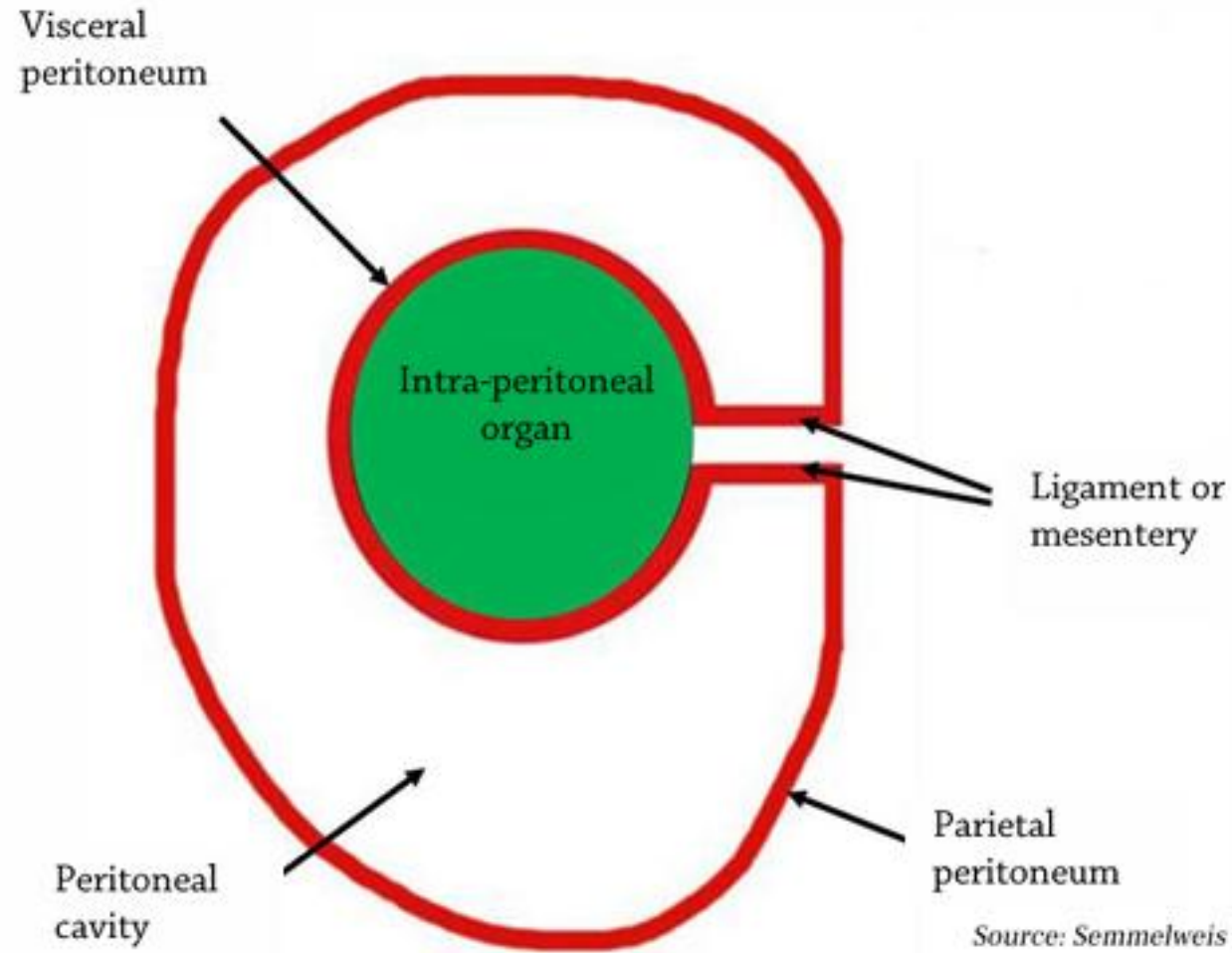

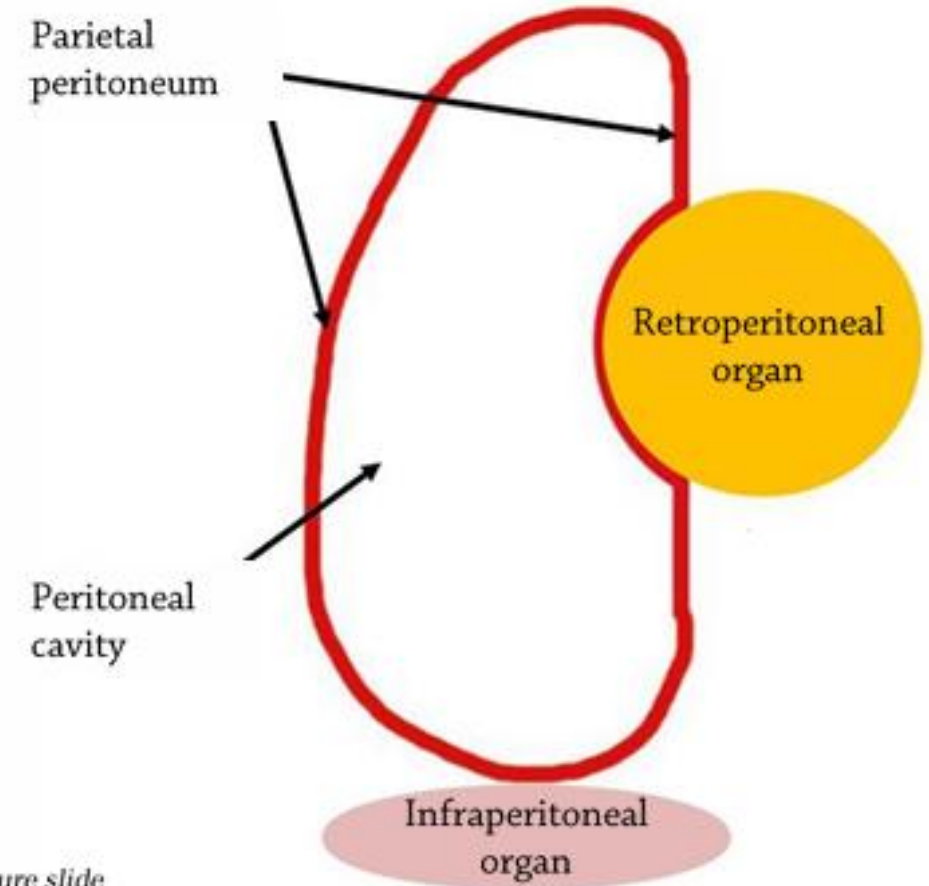

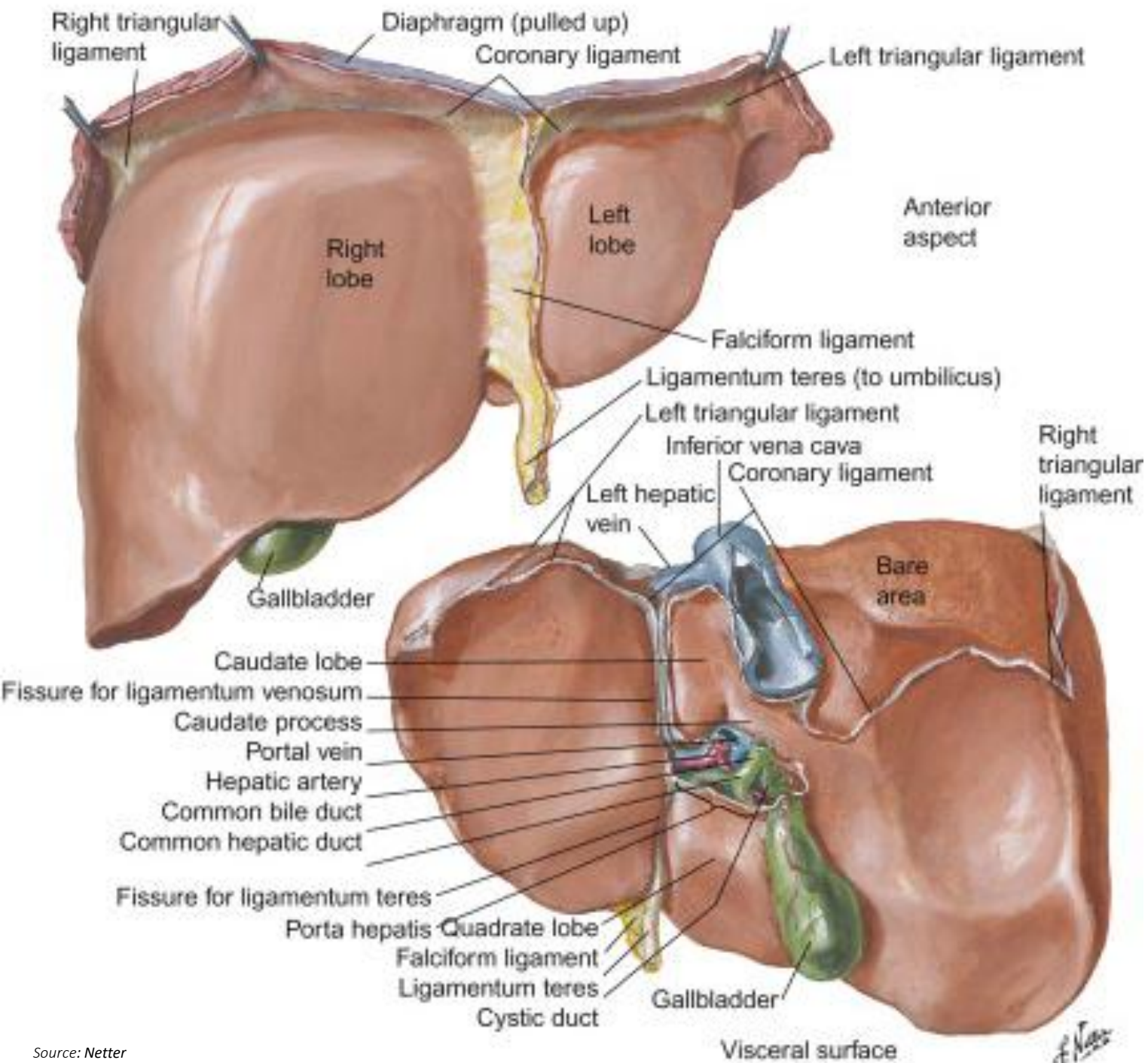

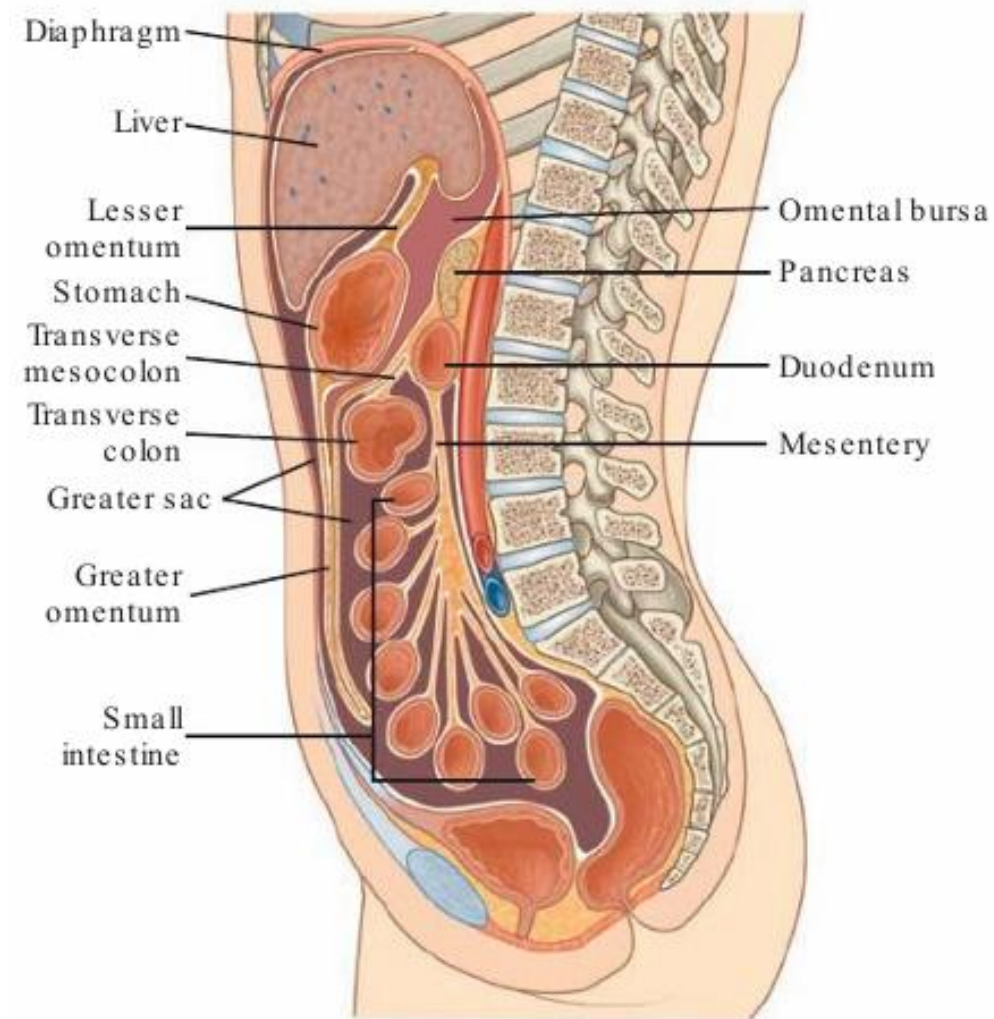

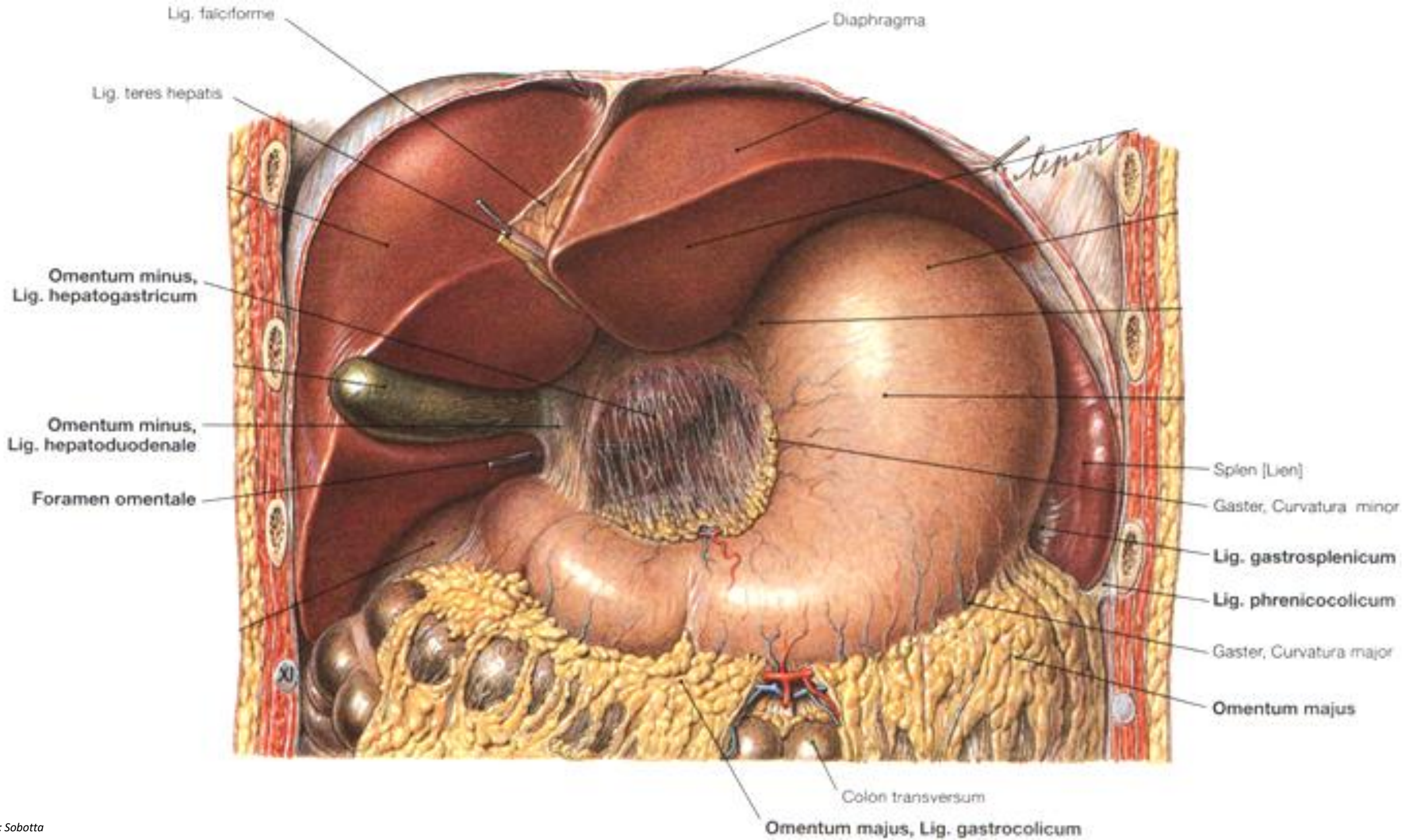

Diaphragmatic surface of the liver

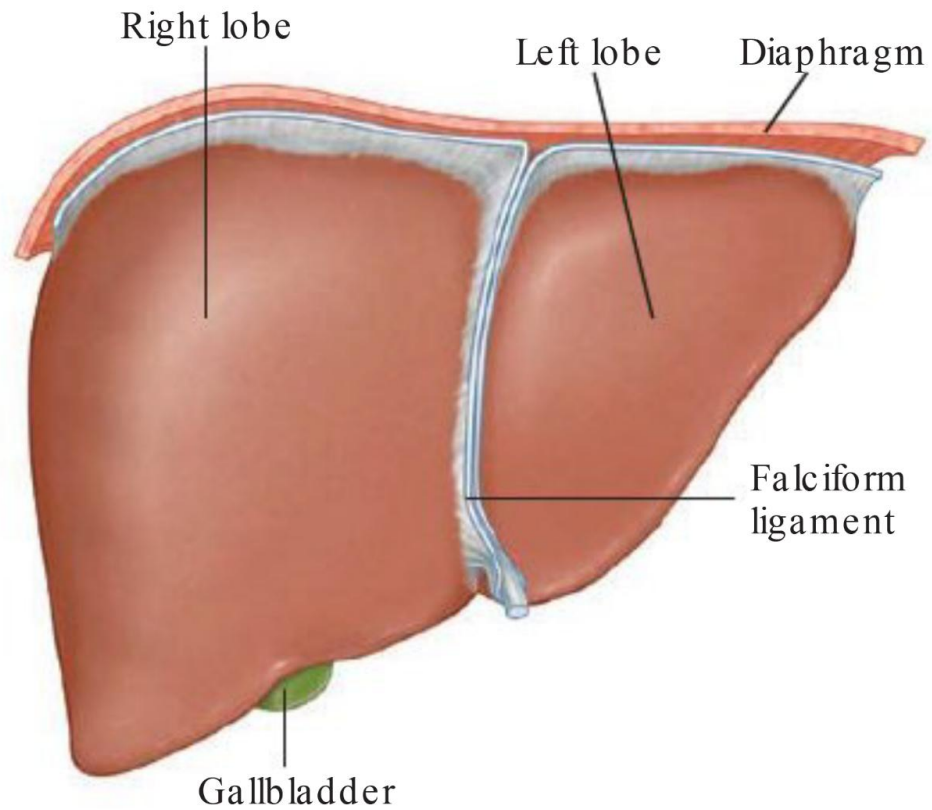

Source: Gray's Basic Anatomy



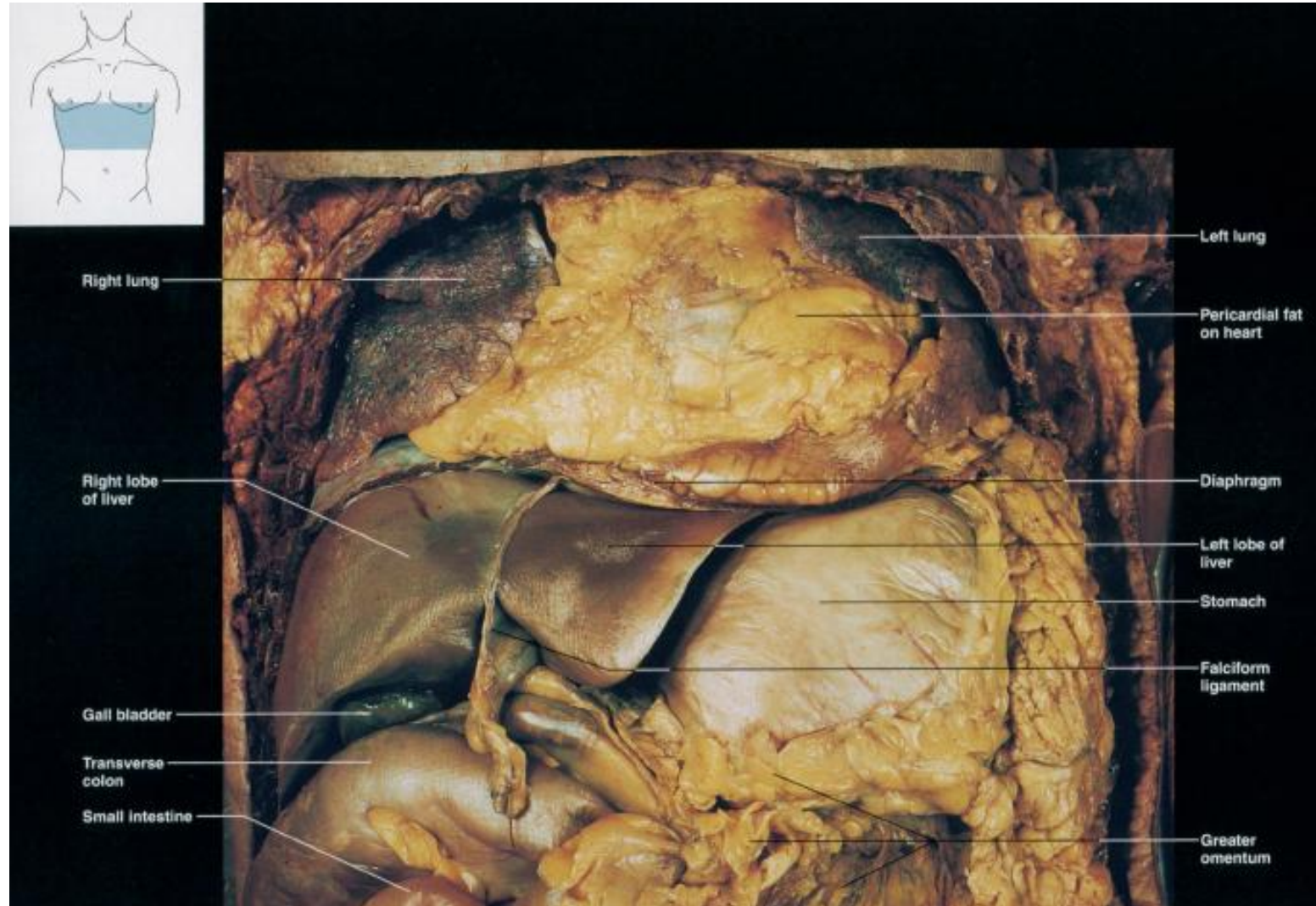

Source: Hutchinson A Brief Atlas of the HUMAN BODY

Visceral surface of the liver





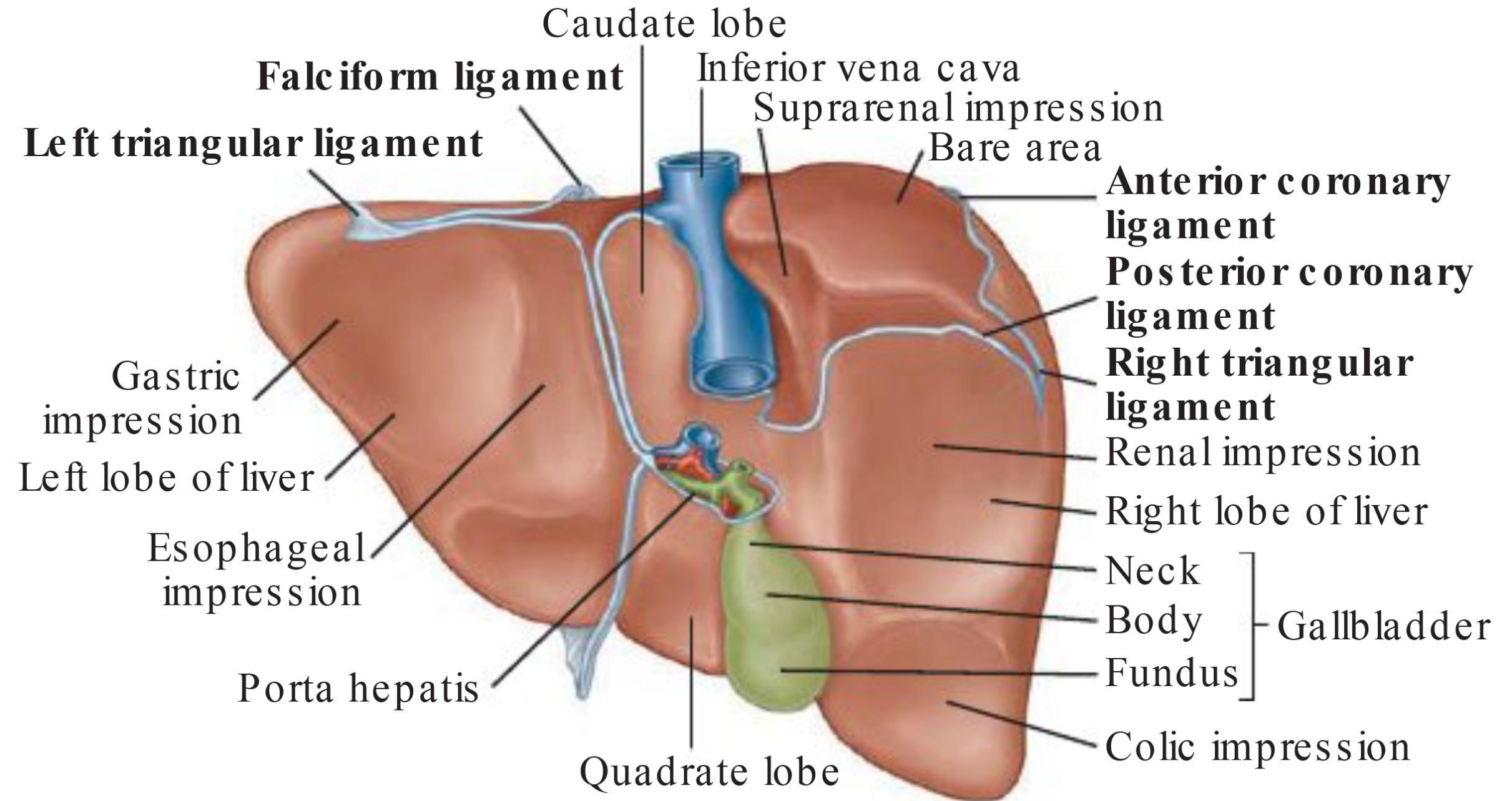

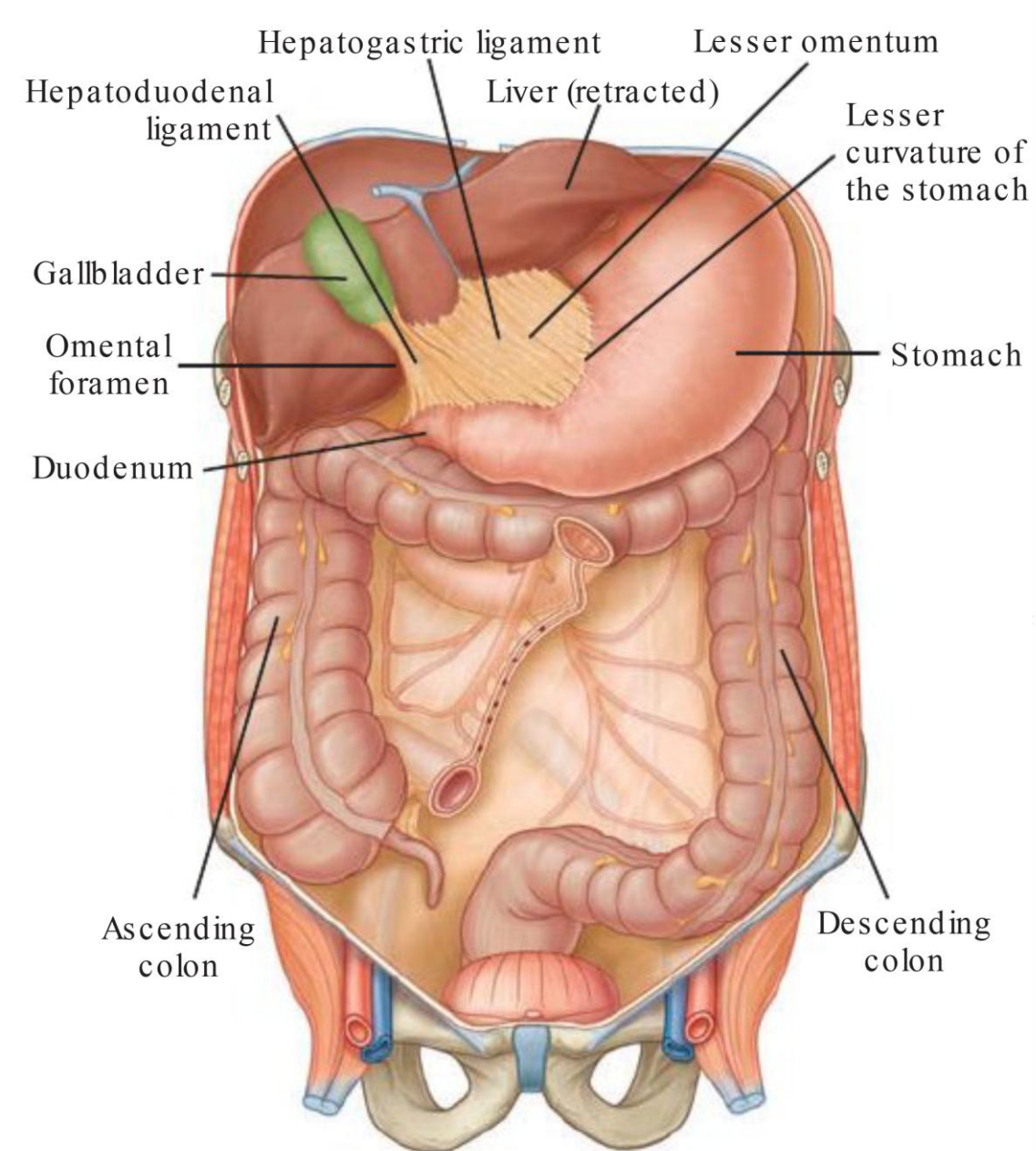

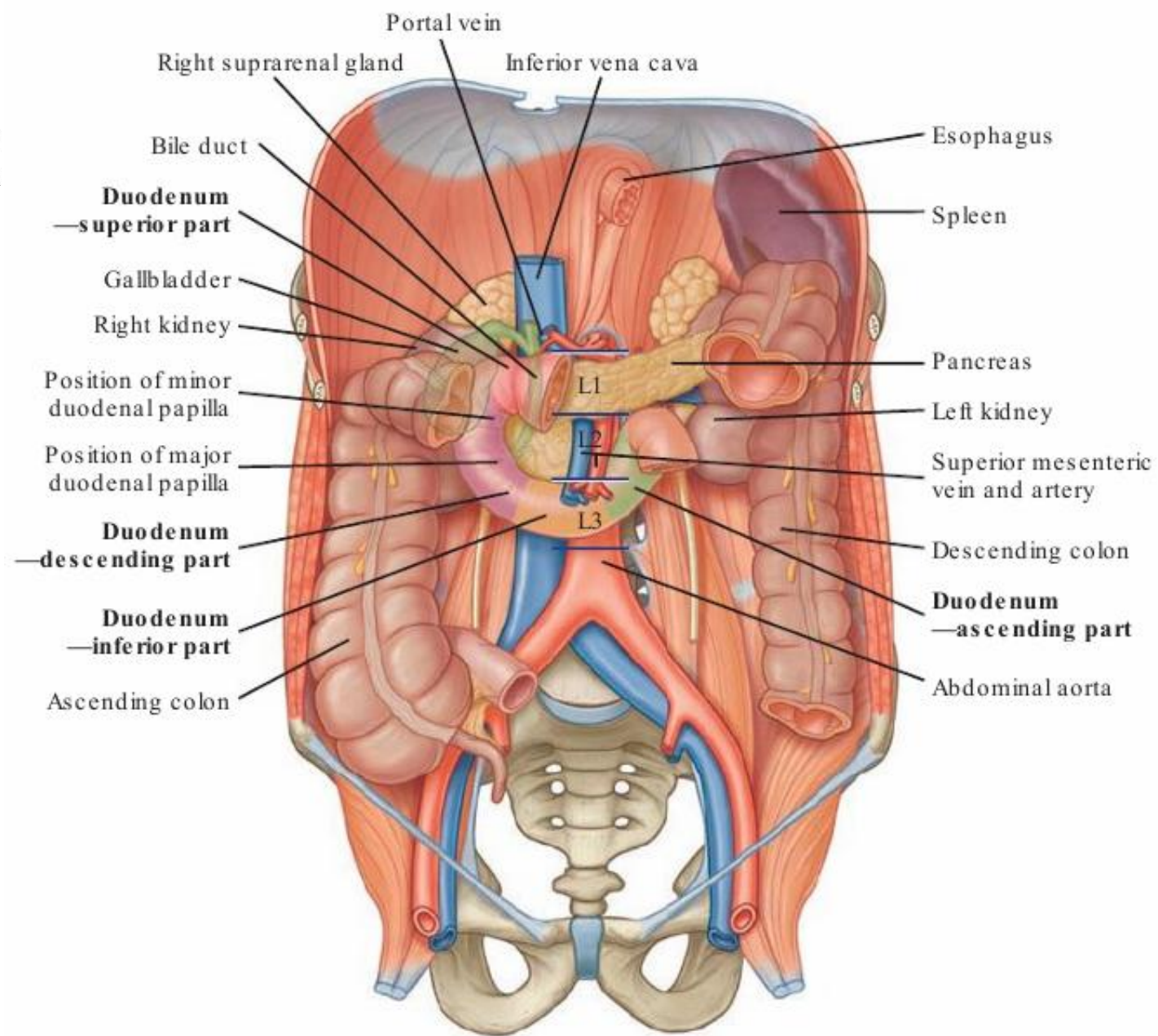

Blood supply to the liver

